# JOURNAL OF CONTEMPORARY MEDICINE

DOI:10.16899/jcm.1317273 J Contemp Med 2023;13(6):1046-1052

Original Article / Orijinal Araştırma



# Gastroprotective Effects of Jujuba (*Ziziphus jujuba*) Fruit Extract Against the Ethanol-Related Gastric Ulcer in Rats

# Jujuba (*Ziziphus jujuba*) Meyve Ekstraktının Ratlarda Etanol ile Oluşturulan Mide Ülserine Karşı Gastroprotektif Etkileri

## DAyhan Tanyeli¹, DMustafa Can Güler¹, DErsen Eraslan², DMehmet Ramazan Bozhüyük³, DFazile Nur Ekinci Akdemir⁴, DErdem Toktay⁵, DNezahat Kurt⁶, DGülay Özkan², DEsra Capanoğlu Güven²

<sup>1</sup>Department of Physiology, Faculty of Medicine, Atatürk University, Erzurum, Turkey <sup>2</sup>Department of Physiology, Faculty of Medicine, Bandırma Onyedi Eylül University, Bandırma, Turkey <sup>3</sup>Department of Horticulture, Faculty of Agriculture, Iğdır University, Iğdır, Turkey <sup>4</sup> Department of Nutrition and Dietetics, High School of Health, Ağrı İbrahim Çeçen University, Ağrı, Turkey <sup>5</sup>Department of Histology and Embryology, Faculty of Medicine, Kafkas University, Kars, Turkey <sup>6</sup>Department of Biochemistry, Faculty of Medicine, Erzincan Binali Yıldırım Üniversitesi, Erzincan, Turkey <sup>7</sup>Department of Food Engineering, Chemical and Metallurgical Engineering Faculty, Istanbul Technical University, Istanbul, Turkey

## Abstract

**Aim**: Gastric ulcer is a global health problem. Alcohol consumption and nonsteroidal anti-inflammatory drugs may lead to gastric ulcers. Here, we examined the possible gastroprotective effects of *Ziziphus jujuba* (Zj) fruit extract on a rat model of ethanol-induced gastric ulcer.

**Material and Method**: Chemical properties of Zj were specified using performance liquid chromatography coupled to mass spectrometry. The animals were administered Zj extract (4-8 ml/kg) before administering absolute ethanol. Oxidative stress and proinflammatory markers, immunoexpression of NF-κB and caspase-3 were measured to evaluate Zj's effects.

**Results**: Zj fruit extract significantly reduced values of cytokines such as TNF- $\alpha$ , IL-1 $\beta$ , and IL-6 and the expressions of NF- $\kappa$ B and caspase-3 in the immunohistologic analysis. We found out ulcerative foci in the ulcer group in the histopathological analysis, while we didn't observe ulcerative foci in the treatment groups.

**Conclusion**: This experimental study showed that Zj fruit ameliorated the ethanol-induced gastric ulcer model in rats.

**Keywords**: Ethanol, gastric ulcer, proinflammatory cytokines, caspase-3, *Ziziphus jujuba* 

# Öz

**Amaç**: Gastrik ülser global bir sağlık sorunudur. Alkol tüketimi ve nonsteroid anti-inflamatuar ilaç kullanımı mide ülserine yol açabilmektedir. Bu çalışmada, *Ziziphus jujuba* (Zj) meyve ekstraktının ratlarda oluşturduğumuz etanol kaynaklı mide ülseri modeli üzerindeki olası gastroprotektif etkilerini inceledik.

**Gereç ve Yöntem**: Zj'nin kimyasal özellikleri kütle spektrometresi ile birleştirilmiş performans sıvı kromatografisi kullanılarak belirlendi. Hayvanlara saf etanol verilmeden önce Zj ekstresi (4-8 ml/kg) uygulandı. Zj'nin etkilerini değerlendirmek için oksidatif stres ve proinflamatuar belirteçler, NF-kB ve kaspaz-3'ün immünoekspresyonu ölçüldü.

**Bulgular**: Zj meyve ektraktı, immünohistolojik analizde TNF-α, IL-1β ve IL-6 gibi sitokinlerin değerlerini ve NF-κB ve kaspaz-3 ekspresyonlarını önemli ölçüde azaltmıştır. Histopatolojik analizde ülser grubunda ülseratif odaklar tespit edilirken, tedavi gruplarında ülseratif odaklar gözlenmedi.

**Sonuç**: Bu deneysel çalışma, Zj meyvesinin sıçanlarda etanol ile indüklenen gastrik ülser modelini iyileştirdiğini göstermiştir.

Anahtar Kelimeler: Etanol, gastrik ülser, proinflamatuar sitokinler, kaspaz-3, *Ziziphus jujuba* 

Corresponding (*İletişim*): Mustafa Can GÜLER, Department of Physiology, Faculty of Medicine, Atatürk University, Erzurum, 25240, Turkey E-mail (*E-posta*): mcanguler@yahoo.com Received (*Gelis Tarihi*): 20.06.2023 Accepted (*Kabul Tarihi*): 11.10.2023



### INTRODUCTION

Gastric ulcers are among the most frequent gastrointestinal disorders worldwide,<sup>[1]</sup> and they don't have a definitive treatment.<sup>[2]</sup> Gastric ulcer is the erosion of gastric mucosa caused by nonsteroidal anti-inflammatory drugs, Helicobacter pylori, alcohol consumption, and stressful conditions.[3,4] Alcohol consumption causes necrosis and vascular damage, resulting in ulceration in the gastric cells;<sup>[4,5]</sup> thus, it increases the gastrointestinal bleeding risk. <sup>[6]</sup> Besides, the administration of alcohol is linked to the regulation of the nitric oxide pathway and diseguilibrium of proinflammatory cytokines.<sup>[5]</sup> The signaling pathway of nuclear factor kappa B (NF-kB) is among the most well-known intracellular signaling pathways of the inflammatory response.<sup>[7]</sup> NF-KB acts in the arrangement of several genes that play a key role in immune responses and inflammatory processes,<sup>[8]</sup> causing activation of various proinflammatory cytokines, like interleukin-1 (IL-1), tumor necrosis factor-α (TNF-α), and interleukin-6 (IL-6).<sup>[9]</sup> Ethanol-induced gastric ulcer raises the NF-KB expression and proinflammatory cytokine production.<sup>[10,11]</sup> Ethanol stimulates epithelial cell apoptosis in the gastric tissue,<sup>[12]</sup> whereas the apoptosis cascade is primarily initiated by caspase-3 activation.[13]

*Ziziphus jujuba* (Zj) is a fruiting plant-specific (jujube) that belongs to the Rhamnaceae family.<sup>[14]</sup> Different parts of Zj have various medicinal features.<sup>[15]</sup> Zj is a species of China with a history extending back over 4000 years. <sup>[16]</sup> Zj extract decreases oxidant and inflammation levels. <sup>[17-19]</sup> while increasing the antioxidant response.<sup>[18,20,21]</sup> Zj polysaccharides reduce various proinflammatory cytokine levels.<sup>[19,22]</sup> In a previous study, Zj stem bark extract prevented gastric mucosal injury created by ethanol in rats. <sup>[23]</sup> Zj lam leaves extract demonstrated anti-ulcer activity.<sup>[24]</sup>

Here, the possible effects of Zj fruit extract on oxidant/ antioxidant parameters, inflammatory markers, and apoptosis in the gastric ulcer model were investigated using biochemicals and histopathological methods. This study's justification is finding a new molecule for the gastric ulcer treatment, which has fewer side effects and performs preventive properties comparing the similar drugs used for this purpose worldwide.

### MATERIAL AND METHOD

#### Ziziphus jujuba Fruit Extract

The jujube fruits (*Ziziphus jujuba* Mill.) were obtained in the harvest season (last week of September) from a commercial orchard in Amasya province in Turkey. Jujube fruits belong to the commercial standard cultivar "Li". After the fruits were washed, the tiny seeds were taken out. The pulpy jujube juices were extracted using a homogenizer<sup>[25]</sup> and given to the rats intragastrically at 4 ml/kg and 8 ml/ kg.

#### **Animals and Ethical Approval**

All animal applications, including surgical and medical procedures, were accepted by the Animal Experiments Local Ethics Committee, Atatürk University (Protocol no: 19.04.2016/70). The rats were supplied from the Animal Research and Application Center, Atatürk University. They were exposed to a 12 h light/dark cycle at 21°C temperature and %55 humidity. The animals were placed in cages measuring 470×312×260 mm and allowed to feed freely.

#### Induction of Gastric Ulcer by Ethanol and Treatments

In this study, 32 Wistar albino female rats, 20-24 weeks of age,  $257\pm4$  g weighing, were used. 4 random groups were formed (n=8). The control group was intragastrically administered with distilled water for ten days. Ulcer+Zj fruit extract groups were intragastrically administered 4 ml/kg and 8 ml/kg Zj extracts for ten days. The animals in the ulcer group and Zj fruit extract groups were fasted for 24 hours, but they were allowed to reach water before the ulcer model was performed. On the 11<sup>th</sup> day of the experiment, an ulcer model was created by intragastric 5 ml/kg absolute ethanol (99%) administration. After 90 mins, rats were sacrificed. The Stomachs were incised over the greater curvature and washed with saline to clean the blood clots. Later, the samples were fixed on a surface and photographed.

#### The High-Performance Liquid Chromatography (HPLC) Analysis of Fruit Extract Phenolic Profile

HPLC coupled to a photodiode array (HPLC-PDA) to able to determine the phenolic properties of the samples. HPLC-PDA levels were demonstrated as mg/100 ml. Standard calibration curves were prepared via gallic acid, caffeic acid, 4-hydroxy benzoic acid, vanillic acid, p-coumaric acid, catechin, chlorogenic acid, syringic acid, ferulic acid, cyanidin-3-glucosidase, and delphinidin-3-glucosidase. A membrane filter (0.45 µm) was used for samples and stock solutions. A filtered sample (1 ml) was used in vials for analyzing with Waters W600 HPLS system with PDA (Waters 996) detector. Luna C18 column (Phenomenex, Utrecht, The Netherlands), which is heated to 40°C, was preferred as the stationary stage. Solvent A content is distilled water with 0.1% (v/v) trifluoroacetic acid (TFA). Then, solvent B content is acetonitrile with 0.1% (v/v) TFA, acetonitrile with 0.1% (v/v) TFA formed the mobile phase. The flow rate was 1 ml/ minute. The chromatograms were measured at 280, 312, 360, and 520 nm. Retention times and characteristic UV spectra determined the identification, and standard external curves formed quantification.[26]

#### **Tissue Collection and Homogenization**

Gastric tissues were excised and washed with saline to get rid of the stomach's content. Then, photographs were taken macroscopically. The entire stomach was cut into two pieces from minor and major curvatures. One part was kept in 3,7 % formaldehyde for further immunohistochemical and pathological analysis, and the other part was kept in -80°C for further biochemical analysis. Gastric tissue with all layers was homogenized in the ice-cold phosphate buffer (50 mM, pH 7,4). Supernatants were acquired centrifuging homogenates at 3,000 rpm for 15 min at 4°C.

# Spectrophotometric Assays (Evaluation of the content of *Ziziphus jujuba* Fruit Extract)

Free radical clearance activity was evaluated with ABTS (2,2-azino-di-(3-ethylbenzothialozine-sulphonic acid)). The ABTS activity measurement was the modified version of Re et al.<sup>[27]</sup> Antioxidant features of Zj fruit extract content were assessed with cupric reducing antioxidant capacity (CUPRAC) analysis.<sup>[28]</sup> The total phenolic content was examined with Folin–Ciocalteu reagent (FCR) and the method by Folin and Singleton.<sup>[29,30]</sup>

#### **Cytokines Analyses**

An enzyme-linked immunosorbent test (ELISA, BioTEK Powerwave XS Winooski, UK) was performed to examine ethanol's effect on cytokine levels in stomach homogenate. For TNF- $\alpha$  levels, Rat TNF- $\alpha$  ELISA Kit (Cat No:E-EL-R0019, Elabsience); for IL-1 $\beta$  levels, Rat IL-1 $\beta$  ELISA Kit (Cat No:E-EL-R0012, Elabsience); and for IL-6 levels, Rat IL-6 ELISA Kit (Cat No:E-EL-R0015, Elabsience) were used. The measurements were performed according to the manufacturer's instructions.

#### Hematoxylin and Eosin Analyses

All gastric tissues were fixed in 3,7% solution formaldehyde for 48 hours. After the fixation, all stomach samples were routinely examined for the histological tissue processing, as described previously.<sup>[31]</sup> According to this tissue followup procedure, all tissues were kept in increasing alcohol series (50%, 60%, 70%, 80%, 96%, 99% alcohol - 1 hour). It was then kept in 3 different xylene for 15 minutes. Finally, after waiting for 2 hours in melted paraffin, blocking was performed. After the tissue was processed, 5 micrometer thick sections were taken from each paraffin block and staining protocol was passed. Accordingly, all slides were kept in at 60 degrees for 20 minutes, and all slides were kept in xylene for 5 minutes and 3 times due to paraffin was removed. Subsequently, the slides were kept in decreasing alcohol series (99%, 96%, 80%, 70%, 60%, 50% alcohol - 5 minutes), washed for 5 minutes in running water after alcohol and stained in Mayer's hematoxylin for 5 minutes. It was kept in running water for 5 minutes to remove the excess dye. Dyeing was done in alcoholic eosin for 2 minutes. In order to remove the excess dye, it was gently shaken in 96% alcohol 10 times and kept in 99% alcohol for 5 minutes. Finally, it was passed through 3 xylene series (5 minutes), and the slides were covered with a coverslip with adhesive medium.

#### Immunohistochemical Analysis (IHC staining)

Inflammatory and apoptotic features of the groups were examined using caspase-3 (Novus Biological, USA) and NF-κB (Abcam, UK).<sup>[32]</sup> Immunohistochemical staining was

performed by the Ventana BENCHMARK GX automatic immunohistochemistry staining system.<sup>[33]</sup> The sections were investigated by a light microscope (Olympus BH-40). Semi-quantitative scoring was made based on the immunohistochemical staining intensity and dyeing cells number.

#### **Statistical Analysis**

Statistical analysis was established using the one-way ANOVA and Tukey test. The results were demonstrated as mean±standard deviation (SD). A p-value of less than 0.05 was considered significant.

#### RESULTS

#### **Determination of Phenolic Substance Content of Zj Extract**

The HPLC chromatogram (360 nm) of the phenolic substances in the Zj extract is shown in Figure 1. The phenolic and antioxidant substances in the Zj samples are shown in Tables 1 and 2, respectively. Xie et al. found phenolic compounds in jujube and identified them as coumarin, gallic acid, catechin, caffeic acid, chlorogenic acid, guercetin, p-coumaric acid, epicatechin, ferulic acid, and rutin.<sup>[34]</sup> Gallic acid content of pulp samples taken from different growing stages was 3.19-81.27 ppm, catechin content was 3.81-56.62 ppm, p-coumaric acid content was 1.21-22.94 ppm, ferulic acid content was 6.16-44.39 ppm, and rutin content was 5.12-47.93 ppm. When these values were compared to this study, the contents of gallic acid, catechin, and p-coumaric acid were similar; ferulic acid and rutin contents were higher than current results.

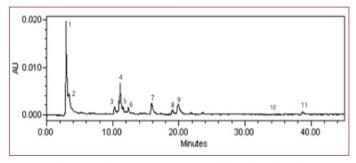

**Figure 1.** The HPLC chromatogram (360nm) of the phenolic substances in the Zj fruit extract. Peak identification;1 Gallic acid; 2 protocatechuic acid; 3 syringic acid; 4 catechin; 5 epigallocatechin; 6 p-coumaric acid; 7 ferulic acid; 8 ellagic acid; 9 rutin; 10 t-cinnamic acid; 11 kaempferol

Table 1. Content of antioxidant substance of jujube samples according to two different methods (CUPRAC and ABTS), Total phenolic substance content according to Folin Ciocalteu reactif (FCR) method.

Parameters	Average±St-dev (mg TEAC/100 ml)
CUPRAC	640.93±93.67
ABTS	4257.45±154.00
FCR	92.55±8.20

	10	
ιu	49	

Table 2. Phenolic substance content of jujube samples			
Parameters	Average (ppm)±St-dev		
Gallic acid	3.20±1.26		
Catechin	6.75±0.71		
Syringic acid	1.08±0.26		
EGC	2.09±0.55		
Ellagic acid	1.28±0.50		
t-Cinnamic acid	1.83±0.33		
Protocatechuic acid	0.75±0.17		
p-Coumaric acid	0.98±0.22		
Ferulic acid	0.26±0.04		
Kaempherol	1.09±0.46		
Rutin	1.97±0.72		

#### **Oxidative Stress and Cytokine Results**

Total antioxidant status (TAS), oxidative stress index (OSI), and total oxidant status (TOS) values were represented in **Table 3**. No significant difference was observed between the all-experiment groups (p>0.05). In the **Figure 2**, IL-1 $\beta$ , TNF- $\alpha$ , and IL-6 levels elevated in the ulcer group compared to the control group (p<0.05). The same parameters declined in the Ulcer+Zj 8 ml/kg group (p<0.05). Results are given in **Figures 2a**, **2b**, and **2c**, respectively.

Table 3. TAS, TOS and OSI levels between groups				
<b>Groups/Parameters</b>	TAS	TOS	OSI	
Control	3.5099±1.50	35.0274±9.25	2.0101±0.15	
Ulcer	3.4644±2.06	55.0556±13.69	1.9880±0.36	
Ulcer+Zj 4 ml/kg	3.1237±1.45	43.5756±18.78	1.6372±0.89	
Ulcer+Zj 8 ml/kg	4.5172±2.77	49.1317±20.31	1.2653±0.83	

Data were analyzed by one-way analysis of variance followed by Tukey test. Values are expressed as mean values±SD. N= 8 per study group. There is no statistical significance between all experimental groups.

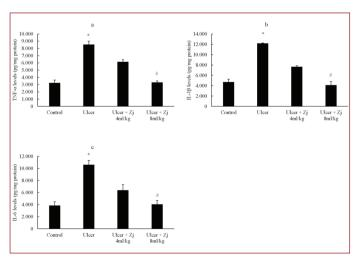

**Figure 2.** Effect of Zj fruit extract on gastric anti-inflammatory and proinflammatory cytokines levels decreased by ethanol. Values are mean  $\pm$  SD. Data were analyzed via one-way ANOVA followed by Tukey test (n= 8 per group). Figure 2a, figure 2b, and figure 2c demonstrate TNF-a, IL-1 $\beta$ , and IL-6 levels, respectively. \*p<0.05; compared to the control group, #p<0.05; compared to the ulcer group.

# Histopathological Observations of Gastric Ulcer Tissues in Rats

Histopathological evaluation (hematoxylin and eosin staining) of groups is shown in **Figure 3**. There was no ulcerative damage in the gastric mucosa of the control group. In the ulcer group, intense neutrophil infiltration with degeneration of the surface epithelium, dilation of the gastric glands, and gastric pits were observed. In the ulcer+Zj 4 ml/kg group, partial irregularity in gastric pits and low neutrophil infiltration was regular and generally resembled a healthy group. Low levels of neutrophil infiltration and necrotic cells were observed.

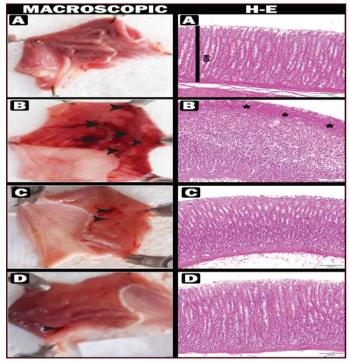

**Figure 3.** Histopathological evaluation of groups. A control group, B ulcer group, C and D Zj fruit extract treatment groups (4 ml/kg and 8 ml/kg, respectively). -Star: Ulcerative area, Arrow: Macroscopic Ulcer Area, GM: Gastric Mucosa, H-E: Hematoxylin and Eosin Staining

In the evaluation of NF- $\kappa$ B and caspase-3 immune reactivity (**Figure 4**), there was excessive immune reactivity in the ulcer group compared to the control group. Also, there was a dose-dependent low immune reactivity in the ulcer+Zj fruit extract groups compared to the ulcer group. The immunohistochemical evaluation was scored as; - (none), + (mild immune reactivity), ++ (moderate immune reactivity), and +++ (excessive immune reactivity) (**Table 4**).

Table 4. Scores of NF-KB and caspase-3 expressions of groups in ethanol-induced stomach ulcer model				
Groups/Parameters	NF-κB	Caspase-3		
Control	+	+		
Ulcer	+++	+++		
Ulcer+Zj 4 ml/kg	+	+		
Ulcer+Zj 8 ml/kg	-	-		
- pope + mild immune reactivity ++ mo	derate immune reactivity ++-	+ excessive immune reactivity		

- none, + mild immune reactivity, ++ moderate immune reactivity, +++ excessive immune reactivity



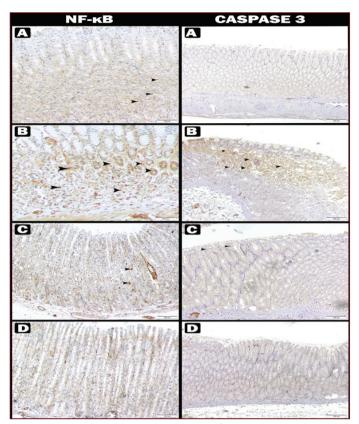

Figure 4. Immunohistochemical evaluation of groups. A control group, B ulcer group, C and D Zj fruit extract treatment groups (4 ml/kg and 8 ml/kg, respectively). -Arrowhead: Immune positive cells.

## DISCUSSION

Alcohol-related gastric ulcer is the primary disorder of the gastrointestinal system.<sup>[35]</sup> Ethanol administration penetrates the gastric mucosa and causes inflammatory cell infiltration. Following, gastric blood flow diminishes, and oxidative stress occurs. Subsequently, bicarbonate decreases gastric mucus and nitric oxide secretion and induces necrotic mucosal damage, leading to cell death.<sup>[11,36-38]</sup> For the first time, this study shows that Zj extract at 4 ml/kg and 8 ml/kg attenuates ethanol-induced gastric ulcer by diminishing oxidative stress and suppressing inflammation.

Ethanol-induced animal gastric ulcer is commonly used to investigate new anti-ulcer drugs.<sup>[39]</sup> Polyphenol and phytochemical compounds have essential roles in the prevention of gastric ulcer.<sup>[40,41]</sup> Ethanol causes gastric mucosal injury through the oxidative stress stimulation pathway in the gastric tissue.<sup>[42]</sup> The leading cause of gastric ulcer is an increase in the balance between the oxidant and antioxidant system in the stomach in favor of oxidant molecules.<sup>[43]</sup> Earlier reports have shown that eliminating free radicals with antioxidant compounds alleviates ethanol-mediated gastric ulcer, and scavenging free radicals with antioxidant compounds prevents ethanol-induced gastric ulcer.<sup>[11,43]</sup> In our study, we represented many phenolic molecules obtained from the Zj extract. Possible effects of these

molecules on gastrointestinal system diseases have been reported. Catechin.<sup>[44]</sup> and gallic acid<sup>[45,46]</sup> have been proven to protect the gastric mucosa by increasing antioxidant levels. Syringic, gallic, cinnamic, p-coumaric, caffeic, ferulic, and protocatechuic acids prevented gastric ulcer through free radical scavenging, lipid peroxidation inhibiting, and antioxidant effects.<sup>[47,48]</sup> Ellagic acid<sup>[49]</sup> and kaempferol<sup>[50]</sup> accelerated ulcer healing. Rutin demonstrated anti-ulcer performance via gastric proton pump inhibition.<sup>[51]</sup> Zi extract has been shown to increase antioxidant levels in various brain regions,<sup>[18]</sup> liver injury<sup>[20]</sup> and nephrotoxicity models.<sup>[21]</sup> In this study, Zj fruit extract's gastroprotective features against ethanol-induced gastric mucosal damage may be related to the phenolic compounds of Zj extract. These results indicate that Zj extract has gastroprotective effects similar to Hamedi et al.[23]

Gastric cell and tissue damage associated with acute and chronic inflammation are caused by ROS overproduction in the stomach.<sup>[42]</sup> Ethanol prompts lipid peroxidation and NFκB expression leading to mucosal hemorrhages and edema in vascular smooth muscle cells and endothelial cells.<sup>[52]</sup> NF-κB causes transcriptional activation of various proinflammatorycytokines, such as TNF- $\alpha$ , IL-1, and IL-6 translocated into the nucleus.<sup>[9]</sup> NF-κB expression and TNF-α, IL-6 production increased significantly in ethanol-induced gastric ulcer.[10,11,53] In particular, the level of cytokines, including TNF- $\alpha$  and IL-6, is critical in determining the severity of ethanol-induced gastric mucosal damage.<sup>[10,38]</sup> TNF-α is secreted during gastric mucosal injury and acts in several mucosal damage steps.<sup>[54]</sup> These results suggest that NF-KB inhibition is vital in gastric ulcer pathogenesis. Molecules present in Zi extract such as gallic acid,<sup>[55]</sup> catechin,<sup>[56]</sup> ellagic acid,<sup>[57]</sup> syringic acid,<sup>[58]</sup> p-Coumaric acid,<sup>[59]</sup> and kaempferol<sup>[60]</sup> suppress inflammation by inhibiting NF-KB activity. Other reports have also shown that Zj extract suppresses lipopolysaccharide-induced NF-KB activity in RAW 264.7 cells<sup>[61]</sup> and inflammation in inflammatory bowel disease and liver injury.<sup>[19,22]</sup> These results are consistent with our data.

Apoptosis is essential for development and homeostasis in most tissue types.<sup>[62]</sup> The caspases are the center of the apoptosis pathway and induce various hydrolysis reactions which cause cell death when activated.<sup>[63]</sup> It is commonly accepted that caspase-3 is a vital effector, and protease, which performs alone or in relationship with apoptosisrelated proteins, participates in hydrolysis.<sup>[64,65]</sup> Caspase-3 is an executive caspase in apoptosis.<sup>[66]</sup> Ethanol induces apoptosis in the gastric tissues and causes gastric mucosal damage. <sup>[12]</sup> Zj fruit extract has decreased neurotoxicity by reducing caspase-3 levels in culture cells.<sup>[17]</sup> In this study, severe immunopositivity was observed in the ulcer group compared to the control group. The groups treated with Zj fruit extracts performed a lower immunopositivity compared to the ulcer group. Thereby, we have determined that the antiapoptotic property of Zj fruit extract may prevent gastric ulcers.

#### CONCLUSION

The present study showed that Zj fruit extract demonstrated immunomodulatory, anti-ulcer, and anti-inflammatory features in the gastric ulcer model induced by ethanol in rats. These effects are related to the activity of a vast number of polyphenols in Zj fruit extract. Finally, further studies are recommended to make the study results more reliable.

### ETHICAL DECLARATIONS

**Ethics Committee Approval**: All animal applications, including surgical and medical procedures, were accepted by the Animal Experiments Local Ethics Committee, Atatürk University (Protocol no: 19.04.2016/70).

Informed Consent: Not available.

**Referee Evaluation Process**: Externally peer-reviewed.

**Conflict of Interest Statement**: The authors have no conflicts of interest to declare.

**Financial Disclosure**: This study was supported by the Department of Scientific Research Projects of Atatürk University (Project no. 2014/145).

**Author Contributions**: All of the authors declare that they have all participated in the design, execution, and analysis of the paper, and that they have approved the final version.

#### REFERENCES

- Hosseini E, Poursina F, de Wiele TV, Safaei HG, Adibi P. Helicobacter pylori in Iran: A systematic review on the association of genotypes and gastroduodenal diseases. J Res Med Sci. 2012;17(3):280-92.
- Almasaudi SB, Abbas AT, Al-Hindi RR, et al. Manuka Honey Exerts Antioxidant and Anti-Inflammatory Activities That Promote Healing of Acetic Acid-Induced Gastric Ulcer in Rats. Evid Based Complement Alternat Med. 2017;2017:5413917.
- 3. Elshazly SM, Abd El Motteleb DM, Ibrahim I. Hesperidin protects against stress induced gastric ulcer through regulation of peroxisome proliferator activator receptor gamma in diabetic rats. Chem Biol Interact. 2018;291:153-61.
- Wasman SQ, Mahmood AA, Salehhuddin H, Zahra AA, Salmah I. Cytoprotective activities of Polygonum minus aqueous leaf extract on ethanol-induced gastric ulcer in rats. J Med Plants Res. 2010;4(24):2658-65.
- Taha MM, Salga MS, Ali HM, Abdulla MA, Abdelwahab SI, Hadi AH. Gastroprotective activities of Turnera diffusa Willd. ex Schult. revisited: Role of arbutin. J Ethnopharmacol. 2012;141(1):273-81.
- 6. Riezzo G, Chiloiro M, Montanaro S. Protective effect of amtolmetin guacyl versus placebo diclofenac and misoprostol in healthy volunteers evaluated as gastric electrical activity in alcohol-induced stomach damage. Dig Dis Sci. 2001;46(8):1797-804.
- Wang J, Liu YT, Xiao L, Zhu L, Wang Q, Yan T. Anti-inflammatory effects of apigenin in lipopolysaccharide-induced inflammatory in acute lung injury by suppressing COX-2 and NF-kB pathway. Inflammation. 2014;37(6):2085-90.
- Lou T, Jiang W, Xu D, Chen T, Fu Y. Inhibitory Effects of Polydatin on Lipopolysaccharide-Stimulated RAW 264.7 Cells. Inflammation. 2015;38(3):1213-20.
- Chen T, Mou Y, Tan J, et al. The protective effect of CDDO-Me on lipopolysaccharide-induced acute lung injury in mice. Int Immunopharmacol. 2015;25(1):55-64.
- Zhao Z, Gong S, Wang S, Ma C. Effect and mechanism of evodiamine against ethanol-induced gastric ulcer in mice by suppressing Rho/NFsmall ka, CyrillicB pathway. Int Immunopharmacol. 2015;28(1):588-95.

- 11. Mei X, Xu D, Xu S, Zheng Y, Xu S. Novel role of Zn(II)-curcumin in enhancing cell proliferation and adjusting proinflammatory cytokinemediated oxidative damage of ethanol-induced acute gastric ulcers. Chem Biol Interact. 2012;197(1):31-9.
- 12. Jiang M, Gao PF, Li HQ, Tian PY, Fan XM. Ghrelin inhibition of ethanolinduced gastric epithelial cell apoptosis is mediated by miR-21. Int J Clin Exp Pathol. 2015;8(5):4662-72.
- Lakhani SA, Masud A, Kuida K, et al. Caspases 3 and 7: key mediators of mitochondrial events of apoptosis. Science. 2006;311(5762):847-51.
- 14. Gao QH, Wu CS, Wang M. The jujube (*Ziziphus jujuba* Mill.) fruit: a review of current knowledge of fruit composition and health benefits. J Agricultur Food Chem. 2013;61(14):3351-63.
- Al-Reza SM, Rahman A, Lee J, Kang SC. Potential roles of essential oil and organic extracts of Zizyphus jujuba in inhibiting food-borne pathogens. Food Chem. 2010;119(3):981-6.
- Huang YL, Yen GC, Sheu F, Chau CF. Effects of water-soluble carbohydrate concentrate from Chinese jujube on different intestinal and fecal indices. J Agr Food Chem. 2008;56(5):1734-9.
- 17. Kaeidi A, Taati M, Hajializadeh Z, Jahandari F, Rashidipour M. Aqueous extract of Zizyphus jujuba fruit attenuates glucose induced neurotoxicity in an in vitro model of diabetic neuropathy. Iran J Basic Med Sci. 2015;18(3):301-6.
- Gupta S, Gupta YK. Combination of Zizyphus jujuba and silymarin showed better neuroprotective effect as compared to single agent in MCAo-induced focal cerebral ischemia in rats. J Ethnopharmacol. 2017;197:118-27.
- 19. Yue Y, Wu S, Li Z, et al. Wild jujube polysaccharides protect against experimental inflammatory bowel disease by enabling enhanced intestinal barrier function. Food Function. 2015;6(8):2568-77.
- 20. Yue Y, Wu S, Zhang H, et al. Characterization and hepatoprotective effect of polysaccharides from *Ziziphus jujuba* Mill. var. spinosa (Bunge) Hu ex H. F. Chou sarcocarp. Food Chem W 2014;74:76-84.
- 21. Awad DS, Ali RM, Mhaidat NM, Shotar AM. Zizyphus jujuba protects against ibuprofen-induced nephrotoxicity in rats. Pharmaceutical Biol. 2014;52(2):182-6.
- 22. Yu L, Jiang BP, Luo D, et al. Bioactive components in the fruits of *Ziziphus jujuba* Mill. against the inflammatory irritant action of Euphorbia plants. Phytomedicine 2012;19(3-4):239-44.
- 23. Hamedi S, Arian AA, Farzaei MH. Gastroprotective effect of aqueous stem bark extract of *Ziziphus jujuba* L. against HCl/Ethanol-induced gastric mucosal injury in rats. J Tradit Chin Med. 2015;35(6):666-70.
- 24. Ganachari MS, Kumar S. Anti-Ulcer Properties of Ziziphus jujuba Lam Leaves Extract in Rats. Journal of Natural Remedies. 2004;4:103-8.
- 25. Colak AM, Kupe M, Bozhuyuk MR, Ercisli S, Gundogdu M. Identification of some Fruit Characteristics in Wild Bilberry (Vaccinium myrtillus L.) Accessions from Eastern Anatolia. Gesunde Pflanz. 2018;70(1):31-8.
- 26. Capanoglu E, de Vos RC, Hall RD, Boyacioglu D, Beekwilder J. Changes in polyphenol content during production of grape juice concentrate. Food Chem. 2013;139(1-4):521-6.
- Re R, Pellegrini N, Proteggente A, Pannala A, Yang M, Rice-Evans C. Antioxidant activity applying an improved ABTS radical cation decolorization assay. Free Radic Biol Med. 1999;26(9-10):1231-7.
- Celik SE, Ozyurek M, Guclu K, Apak R. Determination of antioxidants by a novel on-line HPLC-cupric reducing antioxidant capacity (CUPRAC) assay with post-column detection. Anal Chim Acta. 2010;674(1):79-88.
- 29. Folin OC, V. On tyrosine and tryptophane determinations in proteins. J Biol Chem. 1927;73:627-50.
- 30. Singleton VL. Citation Classic Colorimetry of Total Phenolics with Phosphomolybdic-Phosphotungstic Acid Reagents. Cc/Agr Biol Environ. 1985(48):18-.
- 31. Aksak Karamese S, Toktay E, Unal D, Selli J, Karamese M, Malkoc I. The protective effects of beta-carotene against ischemia/reperfusion injury in rat ovarian tissue. Acta Histochem. 2015;117(8):790-7.
- 32. Ikeda M, Ohkawa S, Okusaka T, et al. Japanese phase I study of GC33, a humanized antibody against glypican-3 for advanced hepatocellular carcinoma. Cancer Sci. 2014;105(4):455-62.

- 33. Cadirci E, Halici Z, Yayla M, et al. Blocking of urotensin receptors as new target for treatment of carrageenan induced inflammation in rats. Peptides. 2016;82:35-43.
- 34. Xie P-j, You F, Huang L-x, Zhang C-h. Comprehensive assessment of phenolic compounds and antioxidant performance in the developmental process of jujube (*Ziziphus jujuba* Mill.). J Function Foods. 2017;36(Supplement C):233-42.
- 35. Stermer E. Alcohol consumption and the gastrointestinal tract. IMAJ. 2002;4(3):200-2.
- 36. Amirshahrokhi K, Khalili AR. Gastroprotective effect of 2-mercaptoethane sulfonate against acute gastric mucosal damage induced by ethanol. Int Immunopharmacol. 2016;34:183-8.
- 37. Bagchi D, Carryl OR, Tran MX, et al. Stress, diet and alcohol-induced oxidative gastrointestinal mucosal injury in rats and protection by bismuth subsalicylate. J Appl Toxicol. 1998;18(1):3-13.
- El-Maraghy SA, Rizk SM, Shahin NN. Gastroprotective effect of crocin in ethanol-induced gastric injury in rats. Chem Biol Interact. 2015;229:26-35.
- 39. Arab HH, Salama SA, Omar HA, Arafa el SA, Maghrabi IA. Diosmin protects against ethanol-induced gastric injury in rats: novel anti-ulcer actions. PLoS One. 2015;10(3):e0122417.
- 40. Zhang H, Tsao R. Dietary polyphenols, oxidative stress and antioxidant and anti-inflammatory effects. Curr Opin Food Sci. 2016;8:33-42.
- 41. Ma N, Sun Y, Yi J, Zhou L, Cai S. Chinese sumac (Rhus chinensis Mill.) fruits alleviate indomethacin-induced gastric ulcer in mice by improving oxidative stress, inflammation and apoptosis. J Ethnopharmacol. 2022;284:114752.
- 42. Li NS, Luo XJ, Dai Z, et al. Beneficial effects of capsiate on ethanolinduced mucosal injury in rats are related to stimulation of calcitonin gene-related Peptide release. Planta Med. 2012;78(1):24-30.
- 43. Al Batran R, Al-Bayaty F, Abdulla MA, et al. Gastroprotective effects of Corchorus olitorius leaf extract against ethanol-induced gastric mucosal hemorrhagic lesions in rats. J Gastroenterol Hepatol. 2013;28(8):1321-9.
- 44. Rao Ch V, Vijayakumar M. Protective effect of (+)-catechin against gastric mucosal injury induced by ischaemia-reperfusion in rats. J Pharmacy Pharmacol. 2007;59(8):1103-7.
- 45. Asokkumar K, Sen S, Umamaheswari M, Sivashanmugam AT, Subhadradevi V. Synergistic effect of the combination of gallic acid and famotidine in protection of rat gastric mucosa. Pharmacologic Rep. 2014;66(4):594-9.
- 46. Sen S, Asokkumar K, Umamaheswari M, Sivashanmugam AT, Subhadradevi V. Antiulcerogenic effect of gallic Acid in rats and its effect on oxidant and antioxidant parameters in stomach tissue. Indian J Pharmaceutic Sci. 2013;75(2):149-55.
- Siddaraju MN, Dharmesh SM. Inhibition of gastric H+, K+-ATPase and Helicobacter pylori growth by phenolic antioxidants of Zingiber officinale. Molecul Nutr Food Res. 2007;51(3):324-32.
- Siddaraju MN, Dharmesh SM. Inhibition of gastric H(+),K(+)-ATPase and Helicobacter pylori growth by phenolic antioxidants of Curcuma amada. J Agricultur Food Chem. 2007;55(18):7377-86.
- Chatterjee A, Chatterjee S, Das S, Saha A, Chattopadhyay S, Bandyopadhyay SK. Ellagic acid facilitates indomethacin-induced gastric ulcer healing via COX-2 up-regulation. Acta Biochim Biophys Sin (Shanghai). 2012;44(7):565-76.
- 50. Li Q, Hu X, Xuan Y, et al. Kaempferol protects ethanol-induced gastric ulcers in mice via pro-inflammatory cytokines and NO. Acta biochimica et Biophysica Sinica. 2018;50(3):246-53.
- 51. Dubey S, Ganeshpurkar A, Shrivastava A, Bansal D, Dubey N. Rutin exerts antiulcer effect by inhibiting the gastric proton pump. Indian J Pharmacol. 2013;45(4):415-7.
- 52. Lee JS, Oh TY, Kim YK, et al. Protective effects of green tea polyphenol extracts against ethanol-induced gastric mucosal damages in rats: stress-responsive transcription factors and MAP kinases as potential targets. Mutat Res. 2005;579(1-2):214-24.
- 53. Li W, Yao H, Niu X, et al. Protective effect of delta-amyrone against ethanol-induced gastric ulcer in mice. Immunobiology. 2015;220(6):798-806.

- 54. Wang T, Leng YF, Zhang Y, Kang YQ, Xue X, Zhang Y. [Preventive effects of ischemic postconditioning and penehyclidine hydrochloride on gastric against ischemia-reperfusion injury in rats]. Zhonghua Yi Xue Za Zhi. 2011;91(16):1130-5.
- 55. Zeng M, Su Y, Li K, et al. Gallic Acid Inhibits Bladder Cancer T24 Cell Progression Through Mitochondrial Dysfunction and PI3K/Akt/NFkappaB Signaling Suppression. Front Pharmacol. 2020;11:1222.
- 56. Lakshmi SP, Reddy AT, Kodidhela LD, Varadacharyulu NC. The tea catechin epigallocatechin gallate inhibits NF-kappaB-mediated transcriptional activation by covalent modification. Arch Biochem Biophys. 2020;695:108620.
- 57. Ahad A, Ganai AA, Mujeeb M, Siddiqui WA. Ellagic acid, an NFkappaB inhibitor, ameliorates renal function in experimental diabetic nephropathy. Chem Biol Interact. 2014;219:64-75.
- 58. Somade OT, Oyinloye BE, Ajiboye BO, Osukoya OA. Syringic acid demonstrates an anti-inflammatory effect via modulation of the NFkappaB-iNOS-COX-2 and JAK-STAT signaling pathways in methyl cellosolve-induced hepato-testicular inflammation in rats. Biochem Biophys Rep. 2023;34:101484.
- 59. Tehami W, Nani A, Khan NA, Hichami A. New Insights Into the Anticancer Effects of p-Coumaric Acid: Focus on Colorectal Cancer. Dose Response. 2023;21(1):15593258221150704.
- 60. Kim JM, Lee EK, Kim DH, Yu BP, Chung HY. Kaempferol modulates proinflammatory NF-kappaB activation by suppressing advanced glycation endproducts-induced NADPH oxidase. Age (Dordr). 2010;32(2):197-208.
- 61. Chen J, Du CY, Lam KY, et al. The standardized extract of *Ziziphus jujuba* fruit (jujube) regulates pro-inflammatory cytokine expression in cultured murine macrophages: suppression of lipopolysaccharide-stimulated NF-kappaB activity. PTR. 2014;28(10):1527-32.
- 62. Brunelle JK, Letai A. Control of mitochondrial apoptosis by the Bcl-2 family. J Cell Sci. 2009;122(Pt 4):437-41.
- 63. Vandenabeele P, Galluzzi L, Vanden Berghe T, Kroemer G. Molecular mechanisms of necroptosis: an ordered cellular explosion. Nat Rev Mol Cell Biol. 2010;11(10):700-14.
- 64. D'Amelio M, Cavallucci V, Cecconi F. Neuronal caspase-3 signaling: not only cell death. Cell Death Differ. 2010;17(7):1104-14.
- 65. Wakeyama H, Akiyama T, Kadono Y, et al. Posttranslational regulation of Bim by caspase-3. Ann N Y Acad Sci. 2007;1116:271-80.
- 66. McIlwain DR, Berger T, Mak TW. Caspase functions in cell death and disease. Cold Spring Harb Perspect Biol. 2013;5(4):a008656.