CASE REPORT

Bilateral double contour on the cardiac borders and a review of the literature

Uğur GÖNLÜGÜR¹, Merve YILMAZ¹, Mustafa REŞORLU², Hasan Oğuz KAPICIBAŞI³

Date of arrival: 28.08.2021; Date of acceptance: 18.11.2021

Corresponding author: Uğur GÖNLÜĞÜR, Address: Çanakkale Onsekiz Mart Üniversitesi, Tıp Fakültesi, Göğüs Hastalıkları Anabilim Dalı, 17100, Çanakkale, Turkey, E-mail: gonlugur@gmail.com, Phone:+902862635950/2775.

ABSTRACT

There is not a systematic review about double contour in thoracic radiography in the literature. We present a 64year-old male patient with bilateral double density sign in chest X-ray. The case was admitted with complaints of syncope to the emergency department. Arterial blood gas analysis was consistent with respiratory failure. A mucoid impaction in the right lower lobe was aspirated during bronchoscopy. Chest computerized tomography demonstrated a huge diaphragmatic hernia and intrathoracic stomach in the posterior mediastinum. The patient was treated with intravenous diazepam for delirium tremens. All related papers were reviewed with Google and Pubmed search using keywords "double contour sign" or "double density sign". In conclusion, pulmonary, cardiac, and retrocardiac mediastinal diseases can cause double density sign.

Keywords: Diagnosis, radiography, thorax, X-rays, critical care, emergencies.

Kalp sınırlarında iki taraflı çift kontur ve literatürün incelenmesi

ÖZET

Literatürde toraks radyografisinde çift konturdan bahseden sistematik bir derleme yoktur. Akciğer grafisinde bilateral çift dansite olan 64 yaşındaki erkek olguyu sunuyoruz. Olgu acil servise bayılma yakınması ile başvurmuştu. Arter kan gazı analizi solunum yetmezliği ile uyumluydu. Sağ alt lobdaki mukus tıkacı bronkoskopi ile aspire edildi. Göğüs bilgisayarlı tomografisi dev bir diyafragma hernisini ve arka mediyastende intratorasik midenin varlığını gösterdi. Hasta deliryum tremens nedeniyle intravenöz diazepam ile tedavi edildi. Google ve Pubmed "çift kontur bulgusu" veya "çift dansite bulgusu" anahtar kelimeleri ile taranıp tüm ilişkili yazılar incelendi. Sonuç olarak pulmoner, kardiyak veya arka mediyastınal hastalıklar çift dansite bulgusuna neden olabilir.

Anahtar kelimeler: Tanı, radyografi, toraks, röntgen, yoğun bakım, aciller.

INTRODUCTION

"Double contour sign" or "double density sign" defines the presence of two curvilinear densities on the cardiac border. This finding classically affects the right side and typically due to left atrial enlargement [1]. In this paper, we present an interesting case presenting with bilateral double contour sign. We could not find a review on "double contour sign" in chest x-ray in the literature. All related papers were collected with Google and Pubmed search using keywords "double contour sign" or "double density sign", and then the reference section of each article was also inspected. The papers about "double contour sign" due to gout or pneumopericardium or foreign body were excluded. The underlying etiology and the side of the involvement of "double contour sign" were recorded.

CASE REPORT

A 64-year-old male patient was brought to the emergency department for loss of consciousness. Vital signs were assessed at the first examination, blood

pressure was 110/70 mmHg, pulse 89 beats/min, temperature 37°C, and blood oxygen saturation 84% at room air. Lung sounds were decreased at the right lower zone. Leukocytes 4000/mm³, haemoglobin 8.6

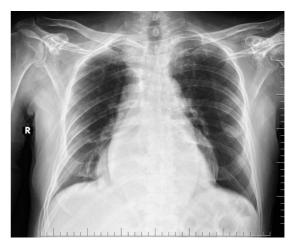

Figure 1. Chest X-ray showing bilateral double contour sign.

¹Canakkale Onsekiz Mart University, Department of Chest Diseases, Canakkale,

²Canakkale Onsekiz Mart University, Department of Radiology, Canakkale,

³Çanakkale Onsekiz Mart University, Department of Thoracic Surgery, Çanakkale.

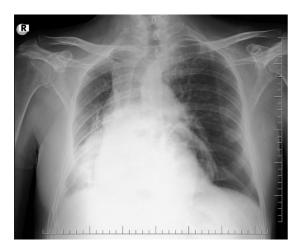

Figure 2. Chest radiograph demonstrating consolidation in right lower lobe associated with volume loss in ipsilateral hemithorax.

g/dL, CRP 5 mg/l, other peripheral blood and biochemical parameters were within normal range. Arterial blood gas analyses showed pH 7.54, PaCO2 43 mmHg, PaO₂ 50 mmHg, and HCO₃ 37 mmol/L. Chest X-ray demonstrated bilateral double contour on the cardiac borders (Figure 1). Chest X-ray repeated because dyspnea became progressively worse, and revealed a new opacity at right lower zone, and volume loss with ipsilateral shift of mediastinum (Figure 2). Chest CT-scan indicated a space-occupying tumor containing fat, air and soft tissue densities in posterior mediastinum and volume loss in right hemithorax (Figure 3). Mucus plug at right lower lobe bronchus was removed by fiberoptic bronchoscopy. Then, haemoglobin saturation was increased from 84% to 94% after bronchoscopy. Multiplanar reconstruction of CT images verified the diagnosis of diaphragmatic hernia (Figure 4), and lung collapse due to intrathoracic stomach (Figure 5). The patient had a long history of alcoholism. He showed significant improvement after administration of intravenous diazepam for delirium tremens. Although the patient did not undergo any surgical procedure, he was discharged by motivating to go a rehabilitation outpatient clinic for his alcohol use disorder.

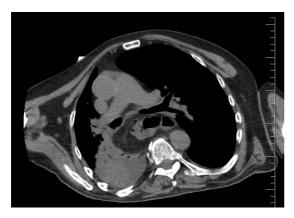

Figure 3. Chest CT-scan revealing a huge heterogeneous tumour at posterior mediastinum.

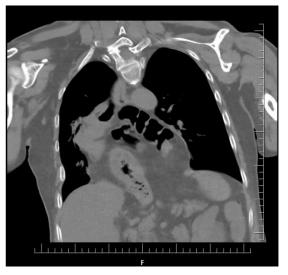

Figure 4. Multiplanar reconstruction of CT images demonstrating hiatal hernia.

DISCUSSION

It is necessary to perform chest X-ray in a patient admitted to emergency department with syncope. In the presence of double contour sign, syncope might be due to free-floating thrombus in the dilated left atrium by obstructing the mitral valve orifice [2]. The combination of double contour sign and syncope is one of the medical emergencies. Consequently, rapid differential diagnosis is important. Left atrial or ventricular compression due to enlarged giant hiatus hernia can cause syncope and bilateral double contour sign like our patient [3,4]. Intrathoracic stomach can cause acute heart failure [5] or cardiac arrest due to obstructive shock [6]. Our patient also had respiratory failure, but this condition was immediately resolved after the aspiration of mucus plug. On the other hand, giant paraoesophageal hernia (where more than half of the stomach is located in the mediastinum) can cause acute [7] or recurrent [8] respiratory failure.

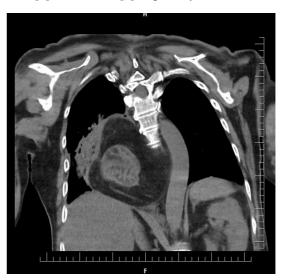

Figure 5. Chest CT-scan showing lung collapse due to intrathoracic stomach

Cardiac haemangioma [9] and myxoma [10] originating from left atrium can cause right-sided double contour sign. On the other hand, pulmonary diseases such as intralobar sequestration [11], and carcinoid tumor [12], left ventricle tumors such as cardiac angiosarcoma [13], and pseudoaneurysm [14] can cause left-sided double contour sign. Esophageal varices can be associated with right-sided [15] or left-sided [16] double density sign. Mediastinal lipomatosis can induce with right-sided [17] or left-sided [18] double contour sign. Extramedullary haematopoiesis can cause bilateral double contour sign [19].

In conclusion, to our knowledge, this is the first systematic review about double contour sign in chest radiograph. Posterior pericardial or subcarinal space occupying lesions can be associated with double contour sign. These lesions can also cause widening of the carinal angle to over 90 degrees in addition to double density sign [1].

Conflict of interest: None

Funding: None

REFERENCES

- 1. Marshall GB, Farnquist BA, MacGregor JH, Burrowes PW. Signs in thoracic imaging. J Thorac Imaging 2006:21(1):76-90.
- 2. Çelik M, Güner A, Alpay E, Toprak C, Kahveci G. Case Image: A ping pong ball in the left atrium. Turk Kardiyol Dern Ars 2018;46(3):237.
- 3. Hirata K, Shimabukuro Y, Takahashi T, Wake M. Syncope due to intracavitary left ventricular obstruction secondary to giant esophageal hiatus hernia. Am J Med Case Rep 2017;5(4):89-93.
- 4. Vanerio G. Syncope caused by huge hiatal hernia. Case Rep Cardiol 2011; 2011:560734.
- 5. Buss G, Mosimann PJ, Moix PA, Hugli O. Acute right and left heart failure caused by an intrathoracic stomach. Am J Emerg Med 2012;30(8): 1658.e1-3.
- 6. Hoelen DWM, van Duijn AL, Meuwese CL, Ruurda JP, Sikma MA. Intrathoracic gastric herniation as a rare cause of cardiac arrest. Netherlands Journal of Critical Care 2014; 18:19-20.
- 7. Soon E, Vickery C, Pulimood T. Stomach versus lungs: The case of a giant hiatal hernia. Thorax 2015;70(2):200-1. 8. Anderson GB, Walsh TE, Swartz SE. Tracheal occlusion from an intrathoracic stomach. Chest 1993;103(2):622-3.
- 9. Lo LJ, Nucho RC, Allen JW, Rohde RL, Lau FY. Left atrial cardiac hemangioma associated with shortness of breath and palpitations. Ann Thorac Surg 2002;73(3):979-81.
- 10. Hirsch JD, Ho VB. Radiology corner. Answer to last month's radiology case and image: Left atrial myxoma. Mil Med 2006;171(9): iv-vi.

- 11. Prasad R, Garg R, Verma SK. Intralobar sequestration of lung. Lung India 2009;26(4):159-61.
- 12. Queiroz RM, Santana DBF, Nastri Filho R, et al. Endobronchial carcinoid tumor: Radiological findings of a clinical case. Rev Assoc Med Bras (1992) 2018;64(1):15-8.
- 13. Tudos Z, Kocher M, Cerna M, et al. "Sun Ray" appearance in a case of cardiac angiosarcoma: A comparison of MRI and PET/CT. Magn Reson Med Sci 2017;16(2):176-80
- 14. Koch KE, Raiszadeh F, Godelman A, Palma E, Forman R. Giant left ventricular pseudoaneurysm and myocardial dissection as a complication of multiple ventricular tachycardia ablations in a patient with cardiac sarcoidosis. Clin Med Insights Cardiol 2015; 9:105-7.
- 15. Wang YW, Lin WT. A retrocardiac opacity in a cirrhotic patient Esophageal varices. International Journal of Clinical & Medical Images 2015; 2(3):1000288.
- 16. Malone JC, Ussavarungsi K, Jolles HI, Johnson MM. An unusual retrocardiac density. Am J Respir Crit Care Med 2013;188(10):1262.
- 17. Dhawan SS, Khouzam R. Atypical mediastinal lipomatosis. Heart Lung 2007;36(3):223-5.
- 18. Puttarajappa C, Dhoble A. Mediastinal lipomatosis as a cause of low voltage complexes on electrocardiogram and widened mediastinum: A case report. Cases J 2008;1(1):171.
- 19. Marchiori E, Escuissato DL, Irion KL, et al. Extramedullary hematopoiesis: Findings on computed tomography scans of the chest in 6 patients. J Bras Pneumol 2008;34(10):812-6.